ACTIVE NEUROMONITORING

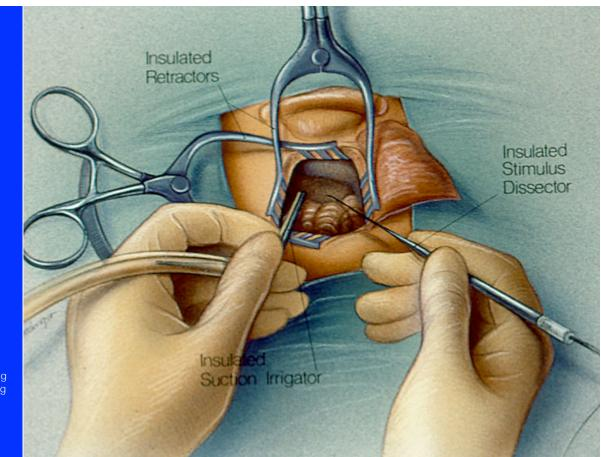

Kartush Stimulating Instruments during cerebellopontine angle surgery. Available from Neurosign.

The Imperative of 'Active' NeuroMonitoring Jack M. Kartush, MD

should surgical techniques. dedicated courses on IOM. monitoring is that a response is Adoption of the operating Consequently, IOM is often only heard if some trauma is microscope and illuminated not used to maximum benefit inflicted upon the nerve. Thus, endoscopes have markedly without an understanding of the information that they altered surgical approaches and newer, optimized techniques. techniques. Similarly, the adoption of intraoperative difference between "Active" neurophysiologic monitoring versus "Passive" monitoring. lends itself to modifying surgical techniques that were once considered the electrodes into the muscles and at least they have been alerted "standard".

many surgeons have only fashioned" way - modifying trauma is severe, then, minimally altered their their technique only if they unfortunately, the damage is techniques - and only rarely hear a response. The problem done.

As technology evolves, so taken the time to attend with this type of "Passive"

Most surgeons place operate in, for lack of a better to the location and or However, in this instance, term, an out dated or "old- sensitivity of the nerve. If the

receive is that the nerve may A key point here is the have been traumatized - but it is post hoc or "after the fact" information.

If the trauma is mild then

IOM is driving changes in surgical technique

In contrast, "Active" monitoring with continuous stimulation during high risk surgical maneuvers provides ongoing proactive information on:

- 1. Nerve location
- 2. Nerve proximity
- 3. Nerve responsiveness

Ongoing knowledge of each of these factors can positively affect the surgeon's dissection. If the surgeon modifies their technique and routinely uses stimulating instruments, then with active monitoring, they are continuously assessing both the location and the integrity of the nerve.

Furthermore, this technique leads to a desired behavior modification: when the surgeon is constantly aware of the location of the nerve, they will manipulate tissue more gently in areas in which the nerve has been identified, while appropriately operating more aggressively in areas in which the nerve has been shown not to be present.

location of the nerve is evident. But with large tumors, the nerve location may not



KSI's allow simultaneous stimulation with surgical dissection. With small tumors, for example, the

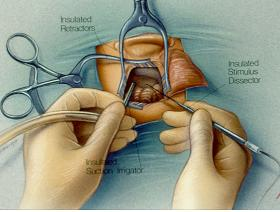

There have never been any reports of neural injury from overstimulation using modern pulsed stimulators.

Jack M. Kartush. MD

become evident until significant amounts of tumor are debulked. But such blind debulking can place the nerve at risk unless the nerve has been first located using electrical stimulation - i.e. "mapping".

While such an active technique is possible without dedicated instruments such as the Kartush Stimulating Instruments (KSI), the nuisance and delays associated with constantly switching between conventional surgical instruments and stimulating probes means that, in practice, the surgeon will only rarely stimulate. KSI's remove the obstacles that prevent active monitoring throughout the entire risky portion of the procedure.

In addition, regular use of KSI's also assures that checking for proper current flow becomes a part of the surgeon's routine - and in so doing can avoid a common source of false negative errors.



KSI

Kartush Stimulating Instruments are insulated to minimize current shunting - except for the final 2mm of working surface.

Safety checklists are becoming standard throughout medicine. They must similarly be applied to monitoring...

Jack M. Kartush, MD

Box 1 Facial nerve monitoring set up

- 1. Ensure that the anesthesiologist avoids the use of long-acting muscle relaxants
- 2. Be wary about local anesthesia (eg, lidocaine or marcaine), which can chemically induce a temporary facial paresis, rendering monitoring useless
- 3. Place electrodes carefully
- 4. After the electrodes are connected to the nerve monitor, check the impedances of the different electrode pairs
- 5. Perform a tap test to check the integrity from the electrode to the recording device
- 6. After incision and soft tissue exposure, check for current flow using a nerve stimulator
- 7. Stimulate the nerve at an early point in the surgery before any significant manipulation of the nerve is performed

Recommendations For Intraoperative Stimulus Levels

First, it is important to note that using modern pulsed, constant stimulation at routine settings, there have never been any reports of neural injury from overstimulation.

This clinical safety track record is reinforced by animal studies. Babin et al developed a cat facial nerve model to assess the safety of continuous facial nerve stimulation. They applied 3 stimulations per second to the cat facial nerve at 1 mA for 1 hour. Kelly & Leonetti demonstrated similar safety in a canine model.

Unnecessary fear of stimulus intensity might lead a surgeon to use too little

current for the task at hand, which can in turn lead to false-negative errors.

Conversely, relatively high levels when working immediately adjacent to the nerve are unlikely to cause any harm - but will result in multiple frequent responses that provide little useful information and thus simply become a distraction.

Below are some practical suggestions I have collated specific to resecting acoustic and meningioma tumors at the cerebellopontine angle.

Typical Stim Levels Intracranial

With small intracanalicular tumors, start at about 0.5mA when you are relatively distant from the nerve and then lower the current to as little as 0.05 to 0.1mA when dissecting directly along the nerve, usually with the <u>curved stimulating</u> <u>needle</u>.

With a large 4 cm tumor, I set the stimulator as high as 1.2 mA just to map out roughly where the nerve is and where it isn't, with the <u>stimulating elevator</u>. As soon as the nerve is identified, stim levels are reduced in that area, as noted above. When performing intracapsular dissection in a 4 cm tumor, I use the <u>stimulating ring curette</u> to scoop out tumor set at approximately ImA - until the capsule becomes thin.

In such a way, one obtains ongoing feedback to know if the capsule is getting thin and if the dissection is getting close to the nerve despite not seeing it. This type of continuous stim dissection monitoring alerts you to nerve proximity - so the surgeon is not just relying on responding to trauma potentials (e.g. trains) once injury has already occurred.

Avoid high stim levels inferiorly at pars nervosa. I have never encountered adverse effects with stimulation of the vagus (eg bradycardia), but if the spinal accessory nerve is inadvertently stimulated, the sudden shoulder contraction can startle the surgeon.

When critical differentiation is required between two ill defined adjacent structures, consider using a bipolar stimulator. Neurosign produces both side-by-side as well as coaxial versions.

The precision of the Kartush bipolars have also been demonstrated to be effective during cervical spine, tethered cord and cerebral peduncle motor mapping.





The precision bipolar probe has the tips only Imm apart and the cathode (stimulating electrode) is identified. It is intended for mastoid surgery when stimulating through the canal wall 70mm electrode length, Imm tip separation, cathode blue, anode white P/N 3604-00

Summary

These are lessons learned from my last 1,100 tumor operations but the concepts are easily extrapolated to other locations. As a rule, extracranial nerves (eg; recurrent laryngeal nerve) are much less sensitive and typically a) require more current for triggered EMG, and b) are far less sensitive to mechanical evoked potentials. Thus, during thyroid surgery, for example, the recurrent laryngeal nerve will have a stimulus threshold of approximately 1mA so it is preferable to begin mapping the nerve at 1.5 to 2 mA.

References

1 Kartush JM: Electroneurography and Intraoperative Facial Nerve Monitoring: A Comparison of Stimulating Electrodes. Monitoring in Contemporary Neurotology. Otolaryngology-Head and Neck Surgery, Vol. 101, No. 4, pp. 496-503, October, 1989

2 Kartush JM, Lundy L: Facial Nerve Outcome in Acoustic Neuroma Surgery. Otolaryngologic Clinics of North America, Vol. 25, No. 3, pp. 623-647, June, 1992

3 Kartush JM, Bouchard KR: Intraoperative Facial Nerve Monitoring: Otology, Neurotology and Skull Base Surgery. Neuromonitoring in Otology and Head and Neck Surgery. J. M.

Kartush, K. R. Bouchard (eds.). Raven Press, New York, ch. 5, pp. 99-120, 1992

4 Babin RW, Ryu JH, McCabe BF. Responses to step and repeated impulse accelerations in second order vestibular neurons of the cat. Am J Otolaryngol. Nov 1980;1(5):385-92.5

5 Kelley TF, Leonetti JP. Facial Nerve Stimulation at the Internal Auditory Canal: An Animal Model and Experimental Assessment. Laryngoscope. 2003 Apr;113(4):643-6.

6 Patni A, Kartush J: Staged resection of large acoustic neuromas. Otolaryng H N Surg, Vol 132/1 pp 11-19, 2005

7 Kartush JM, Niparko JK, et al: Intraoperative Facial Laryngoscope, Vol. 95, pp. 1536-1540, December, 1985

8 Quiñones-Hinojosa A, Lyon R, Du R, Lawton MT. Neurosurgery. 2005 Apr;56(2 Suppl):E439; discussion E439. Intraoperative motor mapping of the cerebral peduncle during resection of a midbrain cavernous malformation: technical case report.

9 Lee GY, Paradiso G, Tator CH, Gentili F, Massicotte EM, Fehlings MG. Surgical management of tethered cord syndrome in adults: indications, techniques, and long-term outcomes in 60 patients. J Neurosurg Spine. 2006 Feb;4(2):123-31. (Describes use of Kartush bipolar)

10 Kelleher MO, Tan G, Sarjeant R, Fehlings MG. J Predictive value of intraoperative neurophysiological monitoring during cervical spine surgery: a prospective analysis of 1055 consecutive patients. Neurosurg Spine. 2008 Mar;8(3):215-21. (Describes use of Kartush bipolar)

To order, please contact:



www.neurosign.com